

SYNCHRONIZED RF & HIFEM: INNER THIGHS MRI STUDY

SAFETY AND EFFICACY OF SIMULTANEOUS APPLICATION OF HIFEM AND SYNCHRONIZED RADIOFREQUENCY FOR NON-INVASIVE FAT REDUCTION AND MUSCLE TONING IN INNER THIGHS: MAGNETIC RESONANCE IMAGING EVALUATION

Diane Duncan MD, F.A.C.S¹

1. Plastic Surgery Associates, Fort Collins, CO, USA

Published in the Journal of Clinical and Aesthetic Dermatology, August 2022

HIGHLIGHTS

- 16 subjects (24-69 years old; BMI 21.3-35.0 kg/m²) received four treatments
- **Fat thickness was reduced** significantly by **27.4%** (1.01±0.17cm) at 3 months follow-up visit
- The average increase in **muscle thickness** was **23.2%** at 3-month follow-up visit
- **94%** of patients reported satisfaction with the treatment results

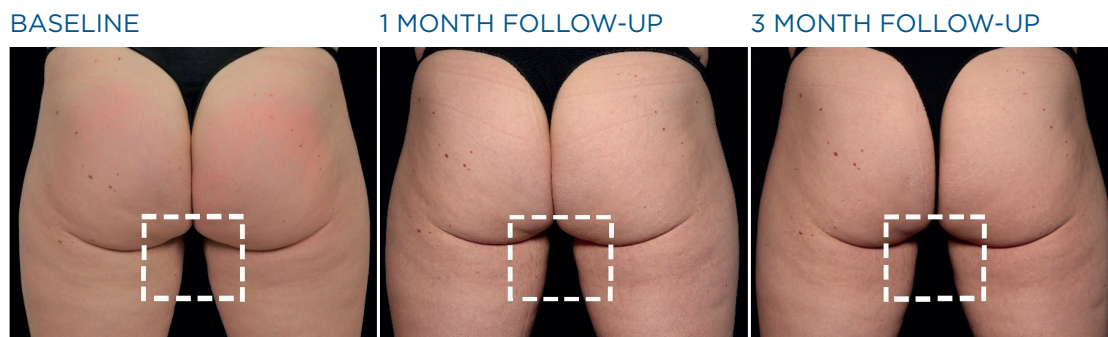

Figure 1: Inner thigh fat loss resulted in a wider gap between the thighs (back view).

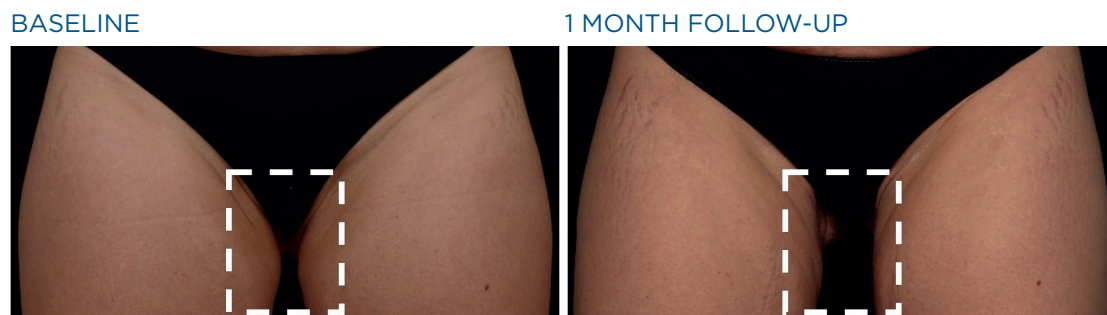

Figure 2: Inner thigh fat reduction at 1-month post-treatment (front view) showing noticeable improvement in both limbs.